



Letter to the Editor

An unusual large metastasis

Fahad Alghithami^{1,*}, Hassan Alghithami¹, Abdulmajid Alghithami², Manal Alghithami³,
Khalid Alghithami⁴, Ghazwa Alghithami¹, Doaa Ghaleb⁵

¹Dept. of Laboratory, King Faisal Hospital, Makkah, Saudi Arabia

²Dept. of Infection Control, King Faisal Hospital, Makkah, Saudi Arabia

³Dept. of Infectious Diseases, Alnoor Specialist Hospital, Makkah, Saudi Arabia

⁴Dept. of Laboratory, Alnoor Specialist Hospital, Makkah, Saudi Arabia

⁵Dept. of Professional Therapy, King Faisal Hospital, Makkah, Saudi Arabia



ARTICLE INFO

Article history:

Received 01-08-2022

Accepted 05-08-2022

Available online 17-08-2022

Keywords:

anal cancer

Buttocks

Colon cancer

Cutaneous metastasis

Rectal cancer Sir

ABSTRACT

This is a concise letter on the observation of a patient with large bilateral asymmetric ulcerative cutaneous metastasis from rectal carcinoma.

This is an Open Access (OA) journal, and articles are distributed under the terms of the [Creative Commons Attribution-NonCommercial-ShareAlike 4.0 License](https://creativecommons.org/licenses/by-nc-sa/4.0/), which allows others to remix, tweak, and build upon the work non-commercially, as long as appropriate credit is given and the new creations are licensed under the identical terms.

For reprints contact: reprint@ipinnovative.com

Sir,

We wish to share our case of a 67-year-old terminally ill male patient from a rural area who presented with large ulcerative masses on both buttocks. This patient died shortly after admission. On conferring with his relatives, we found that he had been diagnosed 9 months earlier with inoperable, nonresectable rectal cancer.

Due to an associated increase in pigmentation of the skin, and before seeing the medical reports, one of the authors (FA) believed it to be a metastasizing anal melanoma. The rectal and skin biopsy revealed a mucinous carcinoma in another hospital. No other clinical data could be obtained, and the relatives declined an autopsy.

Rectal cancer is a frequent human malignant neoplasm and the second most common cancer in the large intestine.¹ The most common areas of metastasis from rectal cancer are the liver, lung, and brain. It can metastasize by



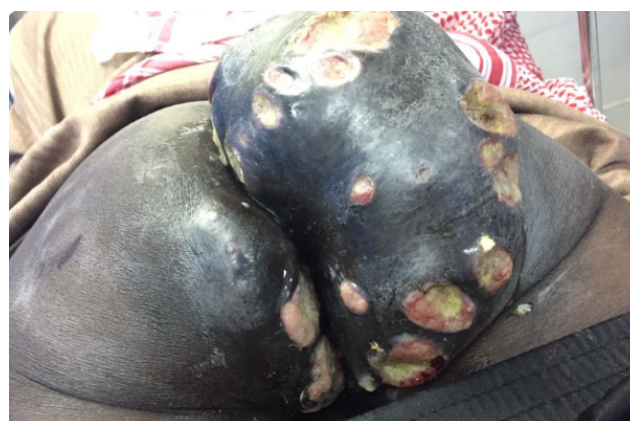

Fig. 1: Large bilateral, asymmetric, ulcerative masses involving both gluteal areas from a rectal carcinoma.

* Corresponding author.

E-mail address: amoa65@hotmail.com (F. Alghithami).

direct extension, as most likely occurred in our case, or by lymphovascular spread. Several factors might influence metastasis in rectal cancer, including the histopathological type.²

Rectal carcinoma metastases to the skin have no distinctive features and could constitute the initial presentation of rectal cancer. There are several reports^{3,4} of cutaneous metastasis from colorectal cancer.

We are not aware of any published case of rectal cancer or any other cancer with a similar morphology as in our case. Pasku et al.⁵ reported a 56-year-old woman who presented with a 3-month history of a painless mass in the upper external area of the left gluteus, which was later confirmed to be a metastasis from an intrapelvic gastrointestinal stromal tumor. This case obviously differs from ours.

Conflict of Interest

None.

References

1. Fazeli MS, Keramati MR. Rectal cancer: a review. *Med J Islam Repub Iran*. 2015;29:171.
2. Hugen N, Van De Velde C, De Wilt J. Metastatic pattern in colorectal cancer is strongly influenced by histological subtype. *Ann Oncol*. 2014;25(3):651–7.
3. Dehal A, Patel S, Kim S. Cutaneous metastasis of rectal cancer: a case report and literature review. *Perm J*. 2016;20(1):74–8.
4. Wang DD, Yang SJ, Chen WX. Breast metastasis from rectal carcinoma: a case report and review of the literature. *Malawi Med J*. 2021;33(3):226–8.
5. Pasku D, Karantanas A, Giannikaki E. Bilateral gluteal metastases from a misdiagnosed intrapelvic gastrointestinal stromal tumor. *World J Surg Oncol*. 2008;6:139. doi:10.1186/1477-7819-6-139.

Author biography

Fahad Algithami, Lab Specialist

Hassan Algithami, Lab Specialist

Abdulmajid Algithami, Physician

Manal Algithami, Physician

Khalid Algithami, Lab Director

Ghazwa Algithami, Lab Specialist

Doaa Ghaleb, Therapist

Cite this article: Algithami F, Algithami H, Algithami A, Algithami M, Algithami K, Algithami G, Ghaleb D. An unusual large metastasis. *Panacea J Med Sci* 2022;12(2):221-222.